Distribution of Microstructural Damage in the Brains of Professional Boxers: A Diffusion MRI Study

Michael H. Chappell, MSc,^{1*} Aziz M. Uluğ, PhD,² Lijuan Zhang, MD,² Marcus H. Heitger, PhD,³ Barry D. Jordan, MD,⁴ Robert D. Zimmerman, MD,² and Richard Watts, PhD¹

Purpose: To investigate and localize cerebral abnormalities in professional boxers with no history of moderate or severe head trauma.

Materials and Methods: Diffusion tensor imaging (DTI) was used to determine the apparent diffusion coefficient (ADC) and fractional anisotropy (FA) in the brains of 81 professional male boxers and 12 male control subjects. Voxel-based analysis (VBA) of both the diffusion and anisotropy values was performed using statistical parametric mapping (SPM). From this objective analysis, regions of microstructural abnormalities in the brains of the boxers were located.

Results: Increases in the ADC, and decreases in FA were identified in deep white matter (WM), while decreases in ADC were identified in cortical gray matter (GM). Regions of positive correlation between ADC and age were also found in both the boxer and control groups, although the regions and strength of the correlation were not the same in each group.

Conclusion: Using VBA, we localized previously unreported abnormalities in the brains of professional boxers. These abnormalities are assumed to reflect cumulative (chronic) brain injury resulting from nonsevere head trauma.

Key Words: boxers; diffusion tensor imaging (DTI); apparent diffusion coefficient (ADC); fractional anisotropy (FA); traumatic brain injury (TBI); voxel-based analysis (VBA) **J. Magn. Reson. Imaging 2006;24:537–542.**

© 2006 Wiley-Liss, Inc.

BRAIN INJURIES from repetitive blows to the head are well reported (1–6). The behavioral symptoms of such

injuries may appear immediately or after a period of many years. Here we report the use of voxel-based analysis (VBA) of diffusion tensor MRI (DTI) data to better understand the distribution of microscopic injuries throughout the brain. This may lead to improved clinical diagnosis of brain damage, and management of cumulative brain damage resulting from repeated but nonsevere blows to the head.

Traumatic brain injury (TBI) has been conventionally thought of as either focal (with macroscopic lesions large enough to be visible to the naked eye in postmortem dissections) or diffuse axonal injury (DAI) (7), where the effects are distributed throughout the white matter (WM). Postmortem studies have supported the belief that DAI is spread more or less uniformly throughout the WM. Recently, however, reservations have been expressed about contrasting DAI with focal traumatic injury. The reality of the damage may be somewhere between these two models (2,8).

It is difficult to reliably detect mild TBI using CT and conventional MRI (9,10). This is because the effects of TBI on cell tissue are microscopic and diffuse (11). There are many reported cases of patients who had normal-appearing CT and/or MRI scans but later presented with unmistakable symptoms of TBI (6,8,12). Similarly, EEG can be used to detect pathologic unspecific alterations with high accuracy, but is not useful for specifying the findings for an exact diagnosis (13). In this study we used DTI (14) to investigate the microscopic abnormalities of the brains of professional boxers. Because DTI is sensitive to diffusion, and diffusion is sensitive to microstructural changes, DTI is able to detect these changes where other imaging techniques may fail (1–6).

Zhang et al (6) found statistically significant increases in the whole-brain apparent diffusion coefficient (ADC) of boxers compared to controls. They also revealed an increase in the spread of the boxers' distribution of coefficients compared to the controls' distribution, suggesting greater heterogeneity of diffusion within the boxers. Furthermore, these increases in diffusion were found to occur before brain abnormalities appeared on standard MR images, establishing diffu-

¹Department of Physics and Astronomy, University of Canterbury, Christchurch, New Zealand.

²Department of Radiology, Weill Medical College of Cornell University, New York, NY, USA.

³Department of Medicine, Christchurch School of Medicine and Health Sciences, Christchurch, New Zealand.

⁴Burke Rehabilitation Hospital, New York, NY, USA.

^{*}Address reprint requests to: M.C., Department of Physics and Astronomy, University of Canterbury, Ilam Road, Private Bag 4800, Christchurch 8020, New Zealand.

E-mail: mhc15@student.canterbury.ac.nz

Received August 15, 2005; Accepted May 4, 2006.

DOI 10.1002/jmri.20656

Published online 28 July 2006 in Wiley InterScience (www.interscience. wiley.com).

sion imaging as an important tool for monitoring the neurological health of boxers.

MATERIALS AND METHODS

In vivo data were acquired from 81 professional male boxers (20–42 years old, median age = 28 years) and 12 male control subjects (22–31 years old, median age = 25.5 years). The control subjects were free from neurological disease and had no boxing history. Informed consent was obtained from all participants. Imaging protocols were approved by the institutional review board. This was part of a screening program that assessed boxers with no symptoms of neurological damage. Conventional MRI of these subjects produced negative or nonspecific findings, including cavum septum pellucidum, subcortical WM disease, and periventricular WM disease.

Whole-brain scans were performed on two GE 1.5T MRI scanners (General Electric Medical Systems, Milwaukee, WI, USA) with 22 mT/m gradient strength. A quadrature head coil was used, and in all cases the section thickness was 5 mm, with no intersection gaps. A 2D spin-echo EPI acquisition was used with TE/TR = 100 msec/12 seconds. An acquisition matrix of 128 × 128 × 30 and $1.7 \times 1.7 \times 5$ mm³ voxels in 26 gradient directions with *b*-values of 815–1152 sec.mm⁻², and six acquisitions with no diffusion weighting was used. The total acquisition time was 6 minutes 24 seconds. No subjects, whether boxers or controls, were excluded from the analysis.

A 3 × 3 diffusion tensor D was fitted at each voxel. From this, the frame-independent ADC and fractional anisotropy (FA) were calculated for each voxel. With D_{11} , D_{22} , and D_{33} being the three eigenvalues of the tensor, we have:

$$ADC = \frac{Trace(\bar{D})}{3} = \frac{D_{11} + D_{22} + D_{33}}{3}$$
(1)

$$FA = \sqrt{\frac{3}{2} \frac{(D_{11} - ADC)^2 + (D_{22} - ADC)^2 + (D_{33} - ADC)^2}{D_{11}^2 + D_{22}^2 + D_{33}^2}}$$
(2)

Statistical parametric mapping (SPM) (15), using the SPM2 package, was used in the analysis. In SPM, each brain is first warped, or normalized, to a standard template such that any given voxel (with fixed coordinates) will represent the same part of the brain in every subject. After smoothing with an 8-mm FWHM Gaussian kernel, the general linear model is used to analyze the variance of measurement at each voxel. To be able to separate voxels with increased ADC (or FA) from those with decreased ADC (or FA), we performed two one-tailed *t*-tests on both ADC and FA. Since the MR images were collected on two different MRI scanners, we removed any scanner effect from the results by using analysis of covariance (ANCOVA), with the scanner treated as a confounding variable.

Once the statistically significant clusters had been identified, the coordinates of the most significant voxel in each cluster were used to identify that voxel as being within the WM or gray matter (GM). This was done using the predefined WM/GM templates of a normal brain in the FreeSurfer software based on the theory of Fischl et al (16) and Witzel et al (17), and then checked against the segmented images of the subjects of this study as produced by SPM5. The appropriate average ADC or FA values for the boxers and the controls at each cluster maximum were then tabulated.

RESULTS

There were regions of increased ADC, decreased FA, and decreased ADC in the boxer group compared to the controls. No regions of increased FA were detected. These regions included the lower brain, the splenium, and cortical regions located laterally and dorsolaterally in both the frontal and posterior lobes. Any apparent differences detected near the edge of the brain should be interpreted with caution because of the possibility of susceptibility artifacts in this region.

Figure 1 shows similar regions of decreased FA to those with increased ADC. The decreases in FA were consistent over neighboring slices and were located primarily in the WM (Table 1). Regions of decreased FA and/or increased ADC, including those that exhibited both effects simultaneously, included the midbrain, internal capsule (including the posterior limb), putamen/globus pallidus, medial temporal lobe, inferior frontooccipital fasciculus and inferior longitudinal fasciculus, and the cerebral peduncle/ corticobulbar/corticospinal tracts.

Both the boxers and controls showed regions of positive correlation between the ADC and age (Fig. 2). This effect appears to be stronger in the boxer group throughout multiple cortical and subcortical regions, particularly in cerebellar regions, with a very strong, symmetric correlation of ADC with age on the lateral periphery of both cerebellar hemispheres. Tests for negative correlation of ADC with age for boxers and controls were both negative.

DISCUSSION

Our study provides important evidence that sustained boxing activity, even in the absence of major trauma, causes specific structural abnormalities in the brain, with increased ADC and/or decreased FA in the internal capsule, putamen, medial temporal lobe, inferior frontooccipital and inferior longitudinal fasciculus, cerebral peduncle, and corticobulbar and corticospinal tracts.

Our voxel-based analysis of DTI data provides an important complement to previous attempts to localize cerebral injury caused by nonsevere head trauma. These efforts have included conventional MRI and functional imaging (18,19), as well as psychometric assessment to link structural damage to functional damage (20).

Our study found abnormalities in multiple brain regions that were manifested as both increases and decreases in ADC, and decreases in FA. Although there are fewer reported studies of FA than of ADC, there is general agreement that TBI will cause a decrease in FA (10,21,22). Our findings of significant decreases in FA

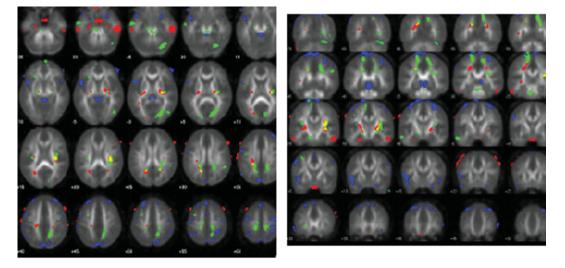

Figure 1. Colored regions showing where the ADC and FA values of the boxers' brains are statistically significantly different from the controls' (P < 0.001), axially and coronally. These regions are superimposed on an average FA map of normalized, undamaged brain. Slices are 5 mm apart. Red represents increased ADC, green is decreased FA, yellow is the overlap of increased ADC and reduced FA, and blue is decreased ADC.

in the boxers support these non-boxing-related studies. Importantly, the areas of decreased FA and increased ADC were located in similar regions, with several overlaps, and were primarily located in the WM (Fig. 1). We report the average values of FA for boxers and controls at the clusters that show a statistically significant decrease (Table 1). This decrease ranged from 7% to 17%.

This study extends the approach of Zhang et al (6), who observed an increase in the whole-brain diffusion of boxers by using voxel-based analysis to localize the areas of increased diffusion. They reported an increase in the whole-brain ADC of boxers compared to controls of nearly 4%. This compares with our results in Table 2, which shows that significant clusters had ADC increases ranging from 9% to 17%. These findings are consistent with a heterogeneous distribution of damage, with some parts of the brain (mainly WM) being substantially more susceptible than others.

Our finding of regions where boxers had smaller ADCs than the controls (Table 3) has two important features. First, almost all of the clusters were identified as comprising both CSF and GM. Second, the ADC values in all of these clusters were higher than those in the Table 2 clusters (which are predominantly WM), and were lower for the boxers than for controls. The values presented are higher than would be expected for brain tissue alone, which suggests that these clusters represent a mixture of CSF and tissue. Decreases in ADC in the boxers compared to the controls may be related to differences in the partial volume averaging of GM and CSF.

The observed changes in ADC and FA indicate that the diffusion abnormalities in boxers are not spread uniformly throughout the brain, and that specific brain regions may be more sensitive to injury from boxingrelated TBI. The results are important in furthering our

Table 1

	Clus	ter max		Region	Corr.p	t vox	FA			
Х	У	z	Tissue				Boxers	Controls	Decrease (%)	
14	-60	42	WM	Precuneus	0.000	5.50	0.32 ± 0.04	0.35 ± 0.07	9	
28	-72	-22	GM	Declive	0.000	4.97	0.22 ± 0.02	0.25 ± 0.02	10	
16	-84	2	WM	Cuneus	0.000	4.93	0.28 ± 0.03	0.32 ± 0.05	14	
-12	-20	-24	WM		0.000	4.11	0.46 ± 0.04	0.49 ± 0.06	6	
46	-76	-4	GM	Midoccipital gyrus	0.000	4.47	0.24 ± 0.03	0.28 ± 0.03	12	
-12	-28	64	WM	Subgyral	0.000	4.72	0.31 ± 0.05	0.36 ± 0.04	15	
52	-46	30	GM	Supramarginal gyrus	0.000	4.03	0.23 ± 0.03	0.28 ± 0.04	17	
-34	4	52	UNC	Midfrontal gyrus	0.002	3.96	0.26 ± 0.04	0.29 ± 0.03	11	
-34	-20	16	UNC	Insula	0.008	3.64	0.30 ± 0.04	0.34 ± 0.05	10	
-26	28	-8	WM	Inferior-frontal gyrus	0.009	3.61	0.34 ± 0.04	0.37 ± 0.07	7	
22	-78	-42	WM	Pyramis	0.021	3.69	0.29 ± 0.04	0.32 ± 0.04	10	
-42	-14	38	UNC	Precentral gyrus	0.147	3.92	0.27 ± 0.03	0.30 ± 0.05	12	

*Clusters are recorded in decreasing order of their statistical significance (corr. p). x, y, z are the Montreal Neurological Institute (MNI) coordinates of the most significant voxel in each cluster. That voxel is then identified as being white matter (WM) or gray matter (GM). UNC = voxel unable to be classified, corr p = corrected P-value for that cluster, t vox = t-value for the given maximum voxel, FA values = the mean and SD at the cluster maximum, Decrease (%) = percentage decrease in the mean boxers' FA compared with the controls.

Table 2

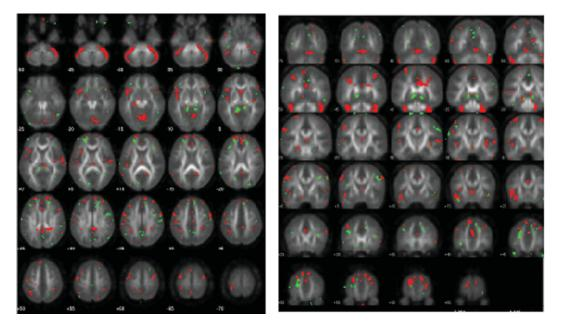

Figure 2. Positive correlations between ADC and age for boxers (red) and controls (green) in axial and coronal sections. Regions of statistically significant correlation (P < 0.001) are superimposed on an average FA image of normalized, undamaged brain to contrast WM and GM.

understanding of ADC and FA as markers of TBI, and demonstrate the utility of DTI in providing evidence of specific structural abnormalities after nonsevere TBI.

Both the boxers and controls showed regions of positive correlation between their ADCs and age. With different numbers of boxers and controls, it is hard to make a comparison between the relative strengths of the boxers' and controls' correlations. However, there seems to be a strong correlation in the cerebellum of the boxers with age, which is not apparent with the controls. This may suggest that boxers sustain chronic damage to their cerebellum that increases with age. Based on this interpretation, age may be seen as a proxy variable for length of time fighting, linking cerebellar damage with the number of shocks sustained. However, Zhang et al (6) found no correlation between diffusion and total rounds of performance, or years of boxing. Also, given that our controls also showed a positive correlation, albeit a weaker and spatially different one, between diffusion and age, further study is needed to determine whether the boxers are different in this regard.

Jantzen et al (9) performed a prospective MR study of sports-related concussion in eight college football players. They observed the effects of mild TBI (MTBI) in several regions, including cerebellar. Soto-Ares et al (23) studied 13 infants with severe TBI and found "unexpected cerebellar atrophy." Chun et al (24) studied 11 healthy volunteers and 27 patients (26-86 years old), and found that diffusion increased with age in periventricular WM. It is possible that other regions have age-dependent diffusion characteristics. Further investigation is needed to determine why the stronger correlation reported in this paper between age and ADC in the boxers did not manifest itself in statistically significant group differences in ADC between the boxers and the controls in the cerebellar region.

Cluster max			Tierre	Desien	0.000	4	ADC (\times 10 ⁻³ mm ² second ⁻¹)		
х	У	z	Tissue	Region	Corr.p	t vox	Boxers	Controls	Increase (%)
-26	-16	-32	UNC	Subgyral	0.000	4.10	0.79 ± 0.08	0.67 ± 0.11	17
34	-22	18	GM	Insula	0.000	4.07	0.73 ± 0.06	0.65 ± 0.06	13
-24	-18	6	WM	Extranuclear	0.000	3.93	0.62 ± 0.03	0.56 ± 0.11	11
-28	-62	14	WM	Subgyral	0.000	3.92	0.75 ± 0.05	0.67 ± 0.05	12
26	-54	24	WM	Subgyral	0.000	3.60	0.72 ± 0.05	0.66 ± 0.03	10
24	-32	38	WM	Subgyral	0.016	3.45	0.64 ± 0.04	0.59 ± 0.05	9
-40	-48	0	WM	Subgyral	0.038	3.49	0.70 ± 0.04	0.63 ± 0.05	10
28	-16	-28	GM	Parahippocampal gyrus	0.094	3.86	0.80 ± 0.05	0.74 ± 0.05	9

Statistically Significant Clusters Where ADC Values for Boxers Are Greater than the ADC Values for Controls*

^{*}Clusters are recorded in decreasing order of their statistical significance (Corr. p). x, y, z are the Montreal Neurological Institute (MNI) coordinates (in mm) of the most significant voxel in each cluster. That voxel is then identified as being white matter (WM) or gray matter (GM). UNC = a voxel that was unable to be classified, Corr.p = corrected *P* value for that cluster, t vox = t-value for the given maximum voxel, ADC = mean and SD at the cluster maximum, Increase (%) = percentage increase in the mean boxers' ADC compared with the controls.

Table 3
Statistically Significant Clusters Where ADC Values for Boxers Are Less Than the ADC Values for Controls*

Cluster max		Tioquo	Pagion	Corr n	+ 1/0/	ADC (\times 10 ⁻³ mm ² second ⁻¹)			
x	У	Z	Tissue	Region	Corr.p	t vox	Boxers	Controls	Decrease (%)
-48	12	-6	GM/CSF	Superior temporal gyrus	0.000	7.66	1.06 ± 0.13	1.26 ± 0.17	18
26	16	-28	GM/CSF		0.000	5.69	1.06 ± 0.11	1.23 ± 0.12	14
2	-38	-16	GM/CSF		0.000	4.90	1.17 ± 0.11	1.37 ± 0.23	14
36	-8	64	GM/CSF	Midfrontal gyrus	0.000	4.83	0.94 ± 0.17	1.22 ± 0.33	23
32	-44	58	GM/CSF	Inferior parietal lobule	0.000	4.73	0.95 ± 0.12	1.14 ± 0.28	17
-24	30	52	GM/CSF	Midfrontal gyrus	0.000	4.47	0.94 ± 0.12	1.10 ± 0.17	15
-52	6	44	GM/CSF	Midfrontal gyrus	0.000	4.38	0.99 ± 0.14	1.16 ± 0.17	15
32	-30	62	UNC	Precentral gyrus	0.000	4.18	0.92 ± 0.13	1.12 ± 0.26	18
18	44	44	GM/CSF	Superior front gyrus	0.000	4.17	1.01 ± 0.14	1.19 ± 0.24	16
54	6	38	GM/CSF	Inferior frontal gyrus	0.000	3.90	0.94 ± 0.14	1.11 ± 0.20	15
-42	-52	56	GM/CSF	Inferior parietal lobule	0.000		1.20 ± 0.21	1.41 ± 0.32	14
48	16	-10	GM/CSF	Superior temporal gyrus	0.001	3.58	1.12 ± 0.13	1.25 ± 0.15	11
-46	-16	54	GM/CSF	Precentral gyrus	0.002	3.94	0.93 ± 0.11	1.06 ± 0.14	12
52	-42	50	UNC	Inferior parietal lobule	0.002	3.89	1.02 ± 0.14	1.22 ± 0.25	16
50	-14	54	GM/CSF	Precentral gyrus	0.002	3.86	0.89 ± 0.13	1.05 ± 0.17	15
-58	-32	44	GM/CSF	Postcentral gyrus	0.008	3.90	0.94 ± 0.13	1.09 ± 0.17	13
40	-62	50	GM/CSF	Superior parietal lobule	0.019	3.79	1.09 ± 0.17	1.27 ± 0.27	15
-22	8	-30	GM/CSF	Uncus	0.074	4.08	1.03 ± 0.11	1.16 ± 0.12	11

*Clusters are recorded in decreasing order of their statistical significance (Corr. p). x, y, z are the Montreal Neurological Institute (MNI) coordinates of the most significant voxel in each cluster. That voxel is then identified as being gray matter (GM) or cerebrospinal fluid (CSF) or comprising both (GM/CSF).

UNC = voxel unable to be classified, Corr p = corrected *P*-value for that cluster, t vox = t-value for the given maximum voxel, ADC = mean and SD at the cluster maximum, Decrease (%) = percentage decrease in the mean boxers' ADC compared with the controls.

Our study differs from many diffusion studies in that our subjects were not scanned because of recent known trauma. Our results therefore relate to the chronic, cumulative effects of repeated blows to the head. Chronic TBI, which represents the cumulative, longterm neurological consequences of repetitive concussive and subconcussive blows to the brain has been studied primarily in relation to boxing, though it may also apply to other contact sports such as soccer, football, ice hockey, and martial arts (5). Slemmer et al (25) hypothesized that repeated TBI may result in cumulative damage to cells of the brain, but they lacked the means to test this in vivo. In vitro tests revealed that cells of the hippocampus may be susceptible to cumulative damage following repeated mild traumatic insults, which is consistent with the abnormalities we observed in the medial temporal lobe in our boxer group. However, they also postulated that cell damage from repeated mild shocks may be quite different from that activated by a single more severe shock.

In conclusion, we have shown that DTI's ability to identify microstructural abnormalities makes it an important diagnostic tool. As far as we are aware, this is the first study to use VBA to objectively analyze microstructural changes throughout the entire brain caused by cumulative, chronic blows to the head. This is an important step in providing in vivo evidence of the effects of chronic head injury, and evaluating the competing theories about concussion. Our results show that these effects on the diffusion in the brain may differ among the WM, GM, and CSF. These results add another dimension to understanding the adverse impact on the brain that multiple concussions can have. While they are not incompatible with current theories on the biomechanics and adverse physical impact of head trauma (26), our observations of the location and extent of cerebral abnormalities within the brain provide important new information about the adverse physical impact of nonsevere head trauma in contact sports, such as boxing.

REFERENCES

- Matser EJT, Kessels AGH, Lezak MD, Troost J, Jordan BD. Acute traumatic brain injury in amateur boxing. Physician Sportsmed 2000;28:87–92.
- Meythaler JM, Peduzzi JD, Eleftheriou E, Novack TA. Current concepts: diffuse axonal injury-associated traumatic brain injury. Arch Phys Med Rehabil 2001;82:1461–1471.
- Jordan BD. Chronic traumatic brain injury associated with boxing. Semin Neurol 2000;20:179–185.
- Moseley IF. The neuroimaging evidence for chronic brain damage due to boxing. Neuroradiology 2000;42:1–8.
- Rabadi MH, Jordan BD. The cumulative effect of repetitive concussion in sports. Clin J Sports Med 2001;11:194–198.
- Zhang LJ, Ravdin LD, Relkin N, et al. Increased diffusion in the brain of professional boxers: a preclinical sign of traumatic brain injury? AJNR Am J Neuroradiol 2003;24:52–57.
- Gennarelli TA, Thibault LE, Graham DI. Diffuse axonal injury: an important form of traumatic brain damage. Neuroscientist 1998;4: 202–215.
- Wu HM, Huang SC, Hattori N, et al. Subcortical white matter metabolic chances remote from focal hemorrhagic lesions suggest diffuse injury after human traumatic brain injury. Neurosurgery 2004;55:1306–1317.
- 9. Jantzen KJ, Anderson B, Steinberg FL, Kelso JAS. A prospective functional MR imaging study of mild traumatic brain injury in college football players. AJNR Am J Neuroradiol 2004;25:738–745.
- Huisman T, Schwamm LH, Schaefer PW, et al. Diffusion tensor imaging as potential biomarker of white matter injury in diffuse axonal injury. AJNR Am J Neuroradiol 2004;25:370–376.
- Huisman T, Sorensen AG, Hergan K, Gonzalez RG, Schaefer PW. Diffusion-weighted Imaging for the evaluation of diffuse axonal injury in closed head injury. J Comput Assist Tomogr 2003;27:5– 11.

- 12. Goetz P, Blamire A, Rajagopalan B, Cadoux-Hudson T, Young D, Styles P. Increase in apparent diffusion coefficient in normal appearing white matter following human traumatic brain injury correlates with injury severity. J Neurotrauma 2004;21:645–654.
- Pointinger H, Sarahrudi K, Poeschl G, Munk P. Electroencephalography in primary diagnosis of mild head trauma. Brain Injury 2002;16:799–805.
- Basser PJ, Mattiello J, Lebihan D. Estimation of the effective selfdiffusion tensor from the NMR spin-echo. J Magn Reson Ser B 1994;103:247–254.
- Worsley KJ, Marrett S, Neelin P, Vandal AC, Friston KJ, Evans AC. A unified statistical approach for determining significant signals in images of cerebral activation. Hum Brain Mapp 1996;4:58–73.
- Fischl B, Liu A, Dale AM. Automated manifold surgery: constructing geometrically accurate and topologically correct models of the human cerebral cortex. Ieee Trans Med Imaging 2001;20:70–80.
- 17. Witzel T, Halgren E, Fischl BR, Liu AK, Ahlfors SP, Dale AM. Spatiotemporal imaging of brain activation using FreeSurfer. Neuroimage 2001;13:S286–S286.
- McAllister TW, Saykin AJ, Flashman LA, et al. Brain activation during working memory 1 month after mild traumatic brain injury—a functional MRI study. Neurology 1999;53:1300–1308.

- Bigler ED. Neuropsychological testing defines the neurobehavioral significance of neuroimaging-identified abnormalities. Arch Clin Neuropsychol 2001;16:227–236.
- Mathias JL, Beall JA, Bigler ED. Neuropsychological and information processing deficits following mild traumatic brain injury. J Int Neuropsychol Soc 2004;10:286–297.
- Arfanakis K, Haughton VM, Carew JD, Rogers BP, Dempsey RJ, Meyerand ME. Diffusion tensor MR imaging in diffuse axonal injury. AJNR Am J Neuroradiol 2002;23:794–802.
- Chan JHM, Tsui EYK, Peh WCG, et al. Diffuse axonal injury: detection of changes in anisotropy of water diffusion diffusionweighted imaging. Neuroradiology 2003;45:34–38.
- Soto-Ares G, Vinchon M, Delmaire C, Abecidan E, Dhellemes P, Pruvo JP. Cerebellar atrophy after severe traumatic head injury in children. Child Nerv Syst 2001;17:263–269.
- 24. Chun T, Filippi CG, Zimmerman RD, Ulug AM. Diffusion changes in the aging human brain. AJNR Am J Neuroradiol 2000;21:1078–1083.
- Slemmer JE, Matser EJT, De Zeeuw CI, Weber JT. Repeated mild injury causes cumulative damage to hippocampal cells. Brain 2002;125:2699–2709.
- Shaw NA. Neurophysiology of concussion. Prog Neurobiol 2002;67: 281–344.